59-year-old female presents with new daily persistent headaches

Jignesh Modi, MD



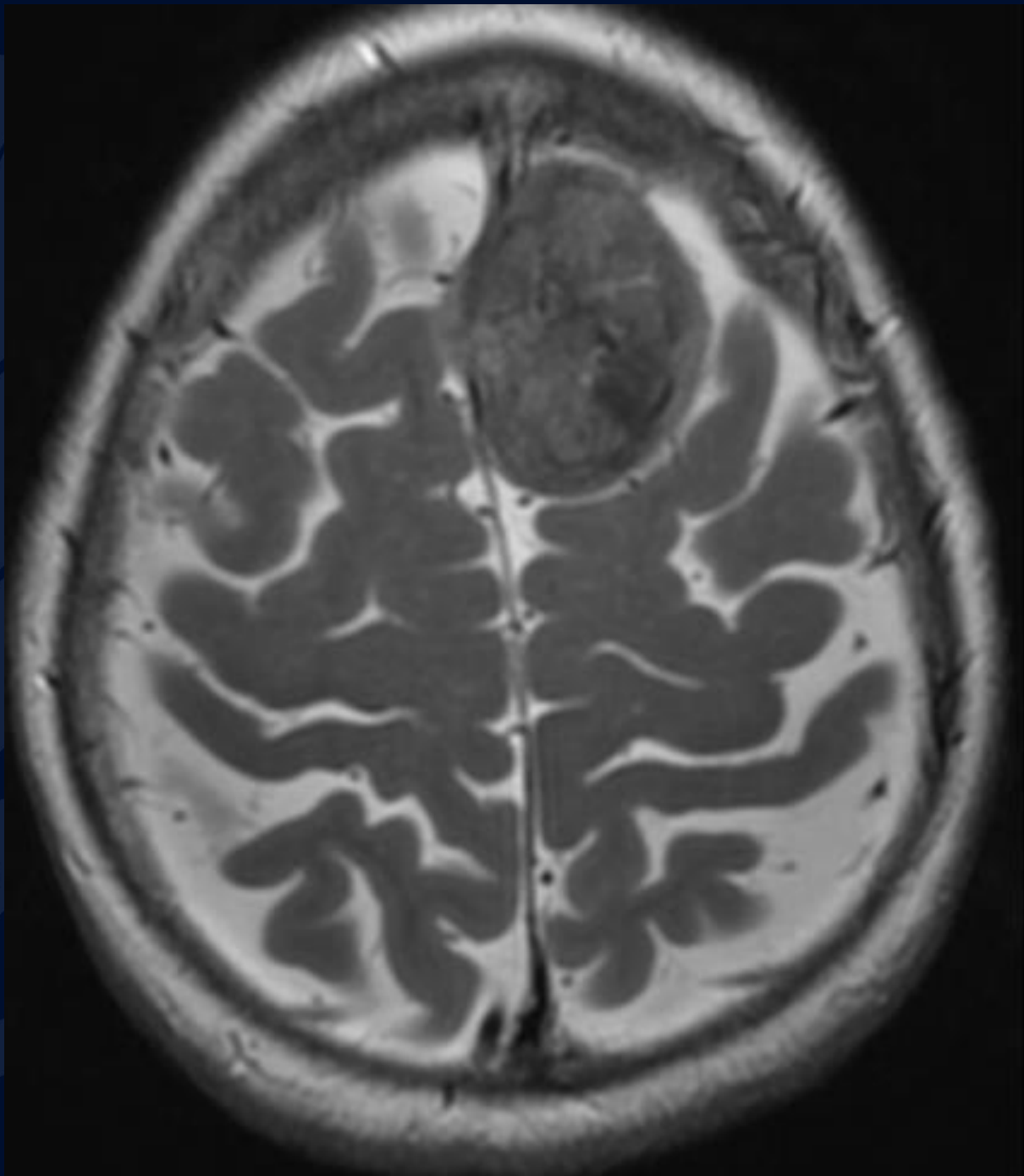

Axial T2



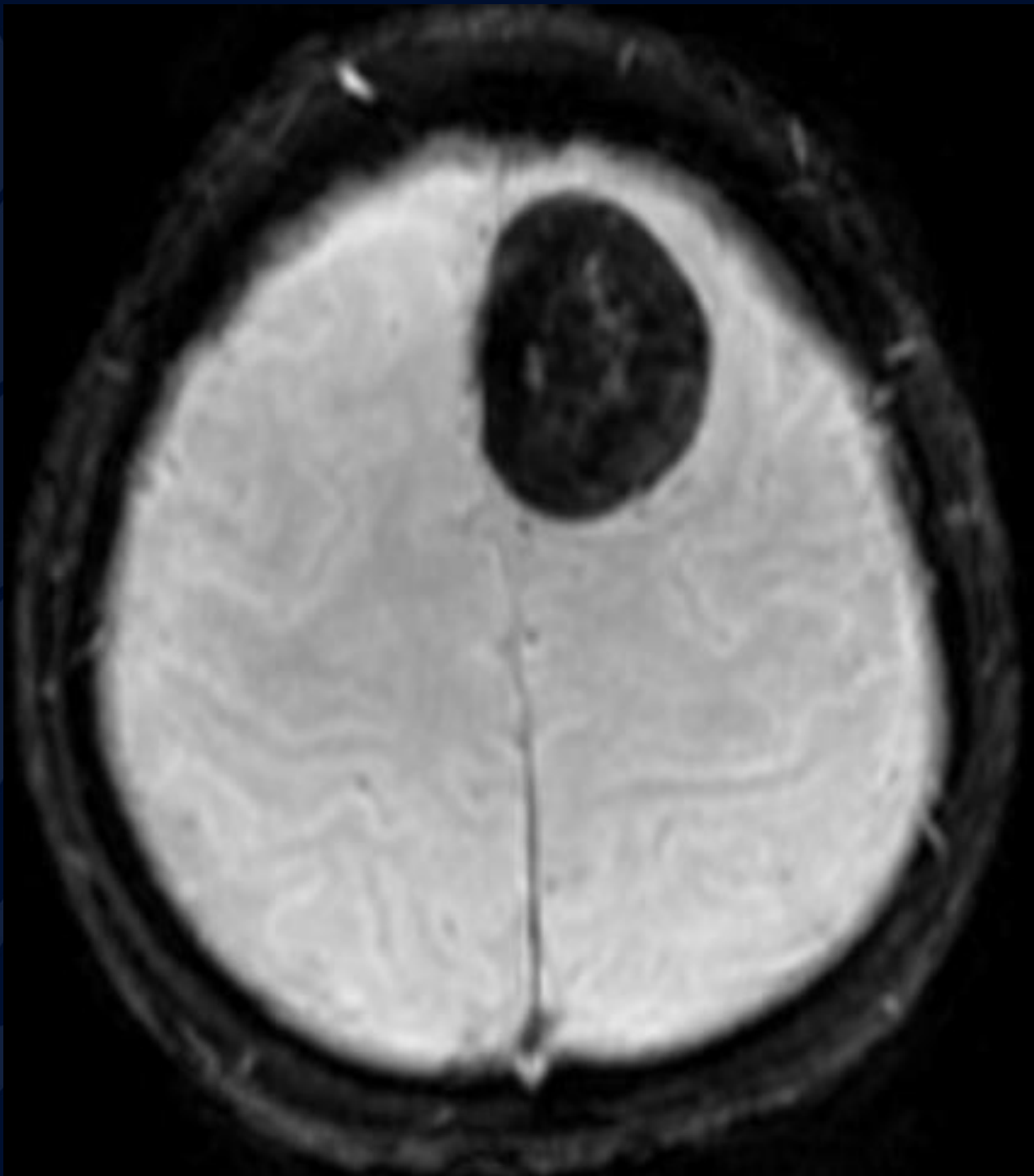

Axial Gradient
Echo



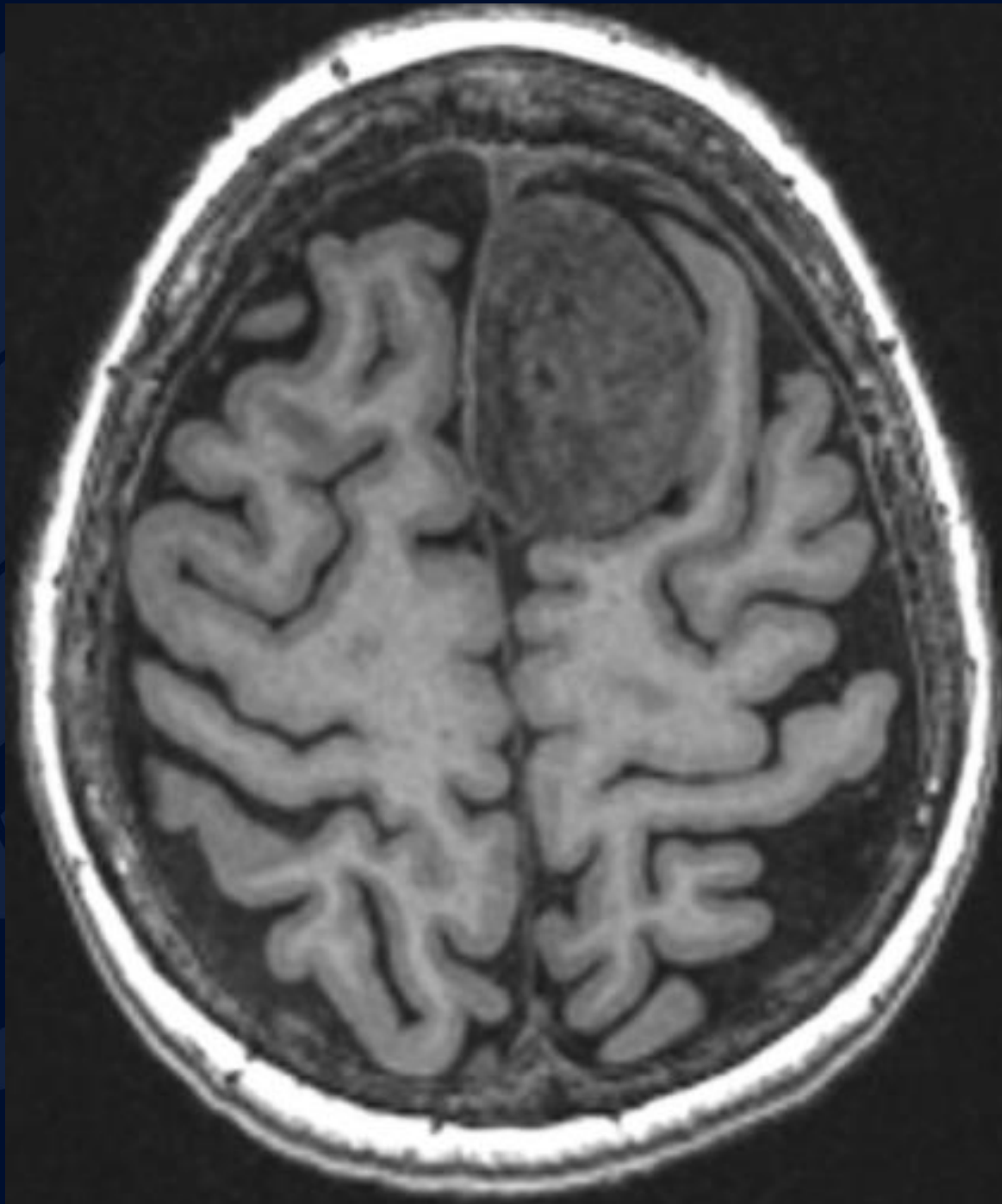

Axial T1 Pre-contrast



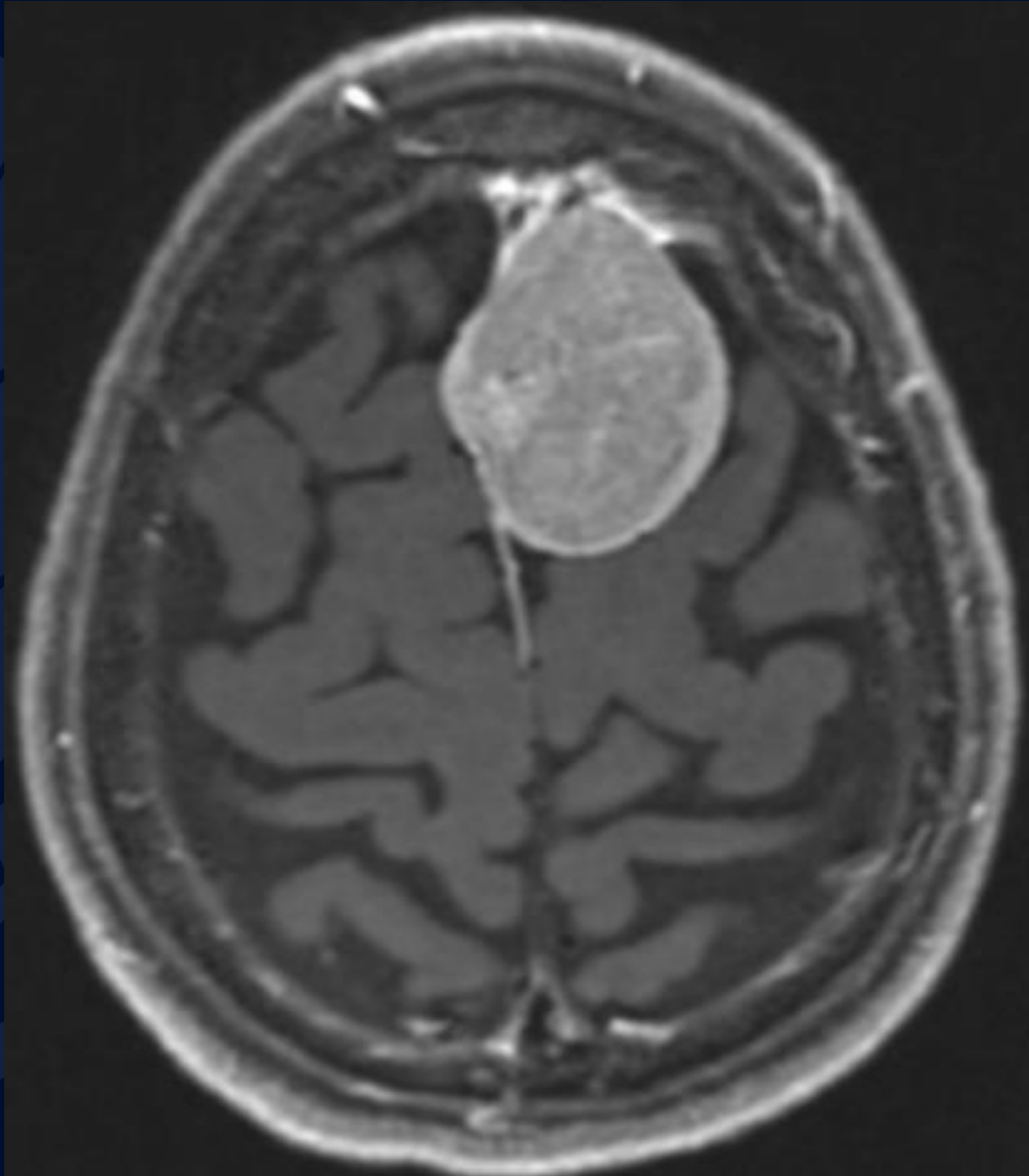

Axial T1 Post-contrast



?

A large, stylized oak leaf graphic in a dark blue color, positioned on the left side of the slide. The leaf has a prominent central vein and several smaller veins branching off it. The overall shape is elongated and tapers towards the top.

Meningioma



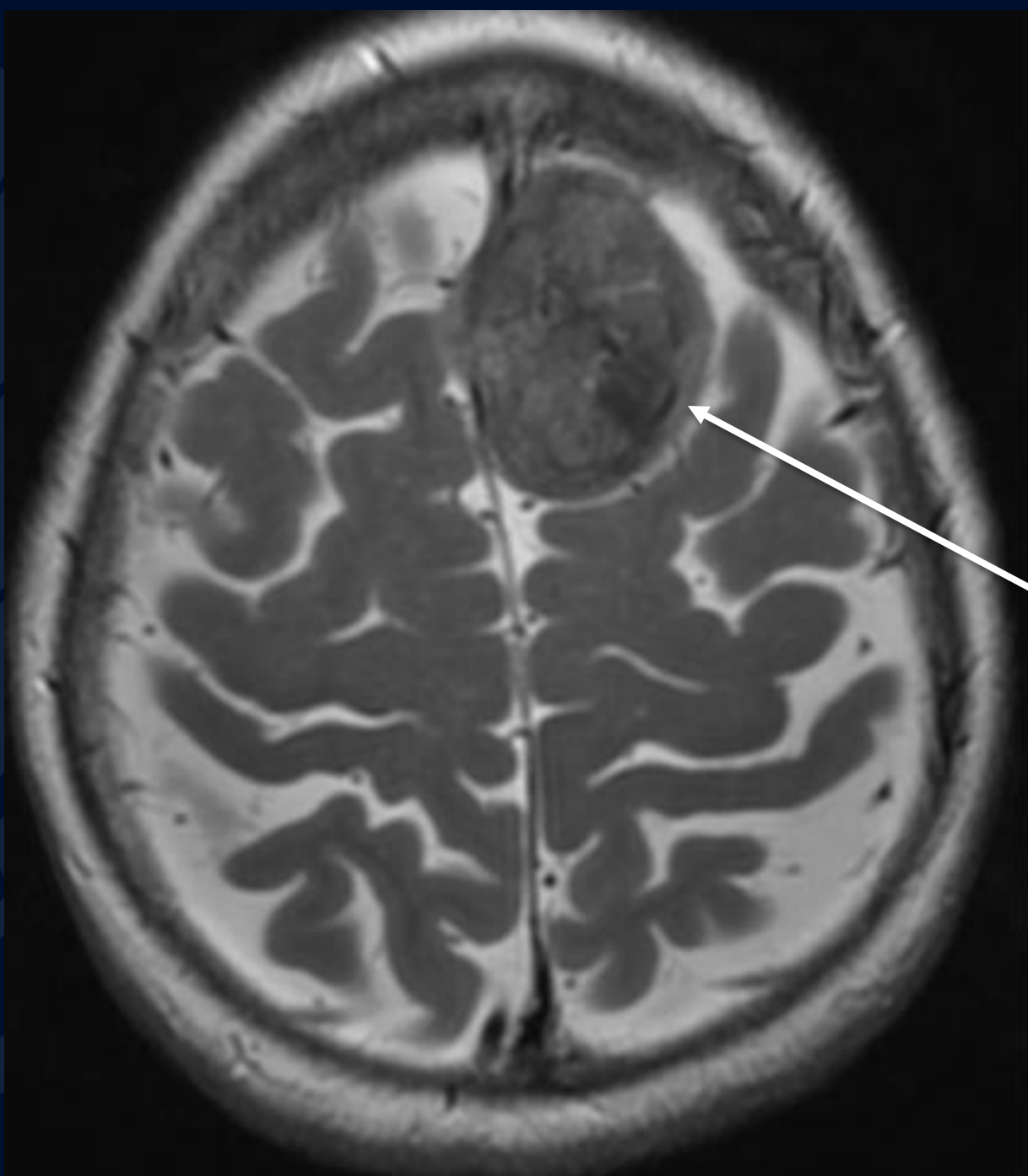

Axial T2

Extra axial mass
with decreased
signal intensity



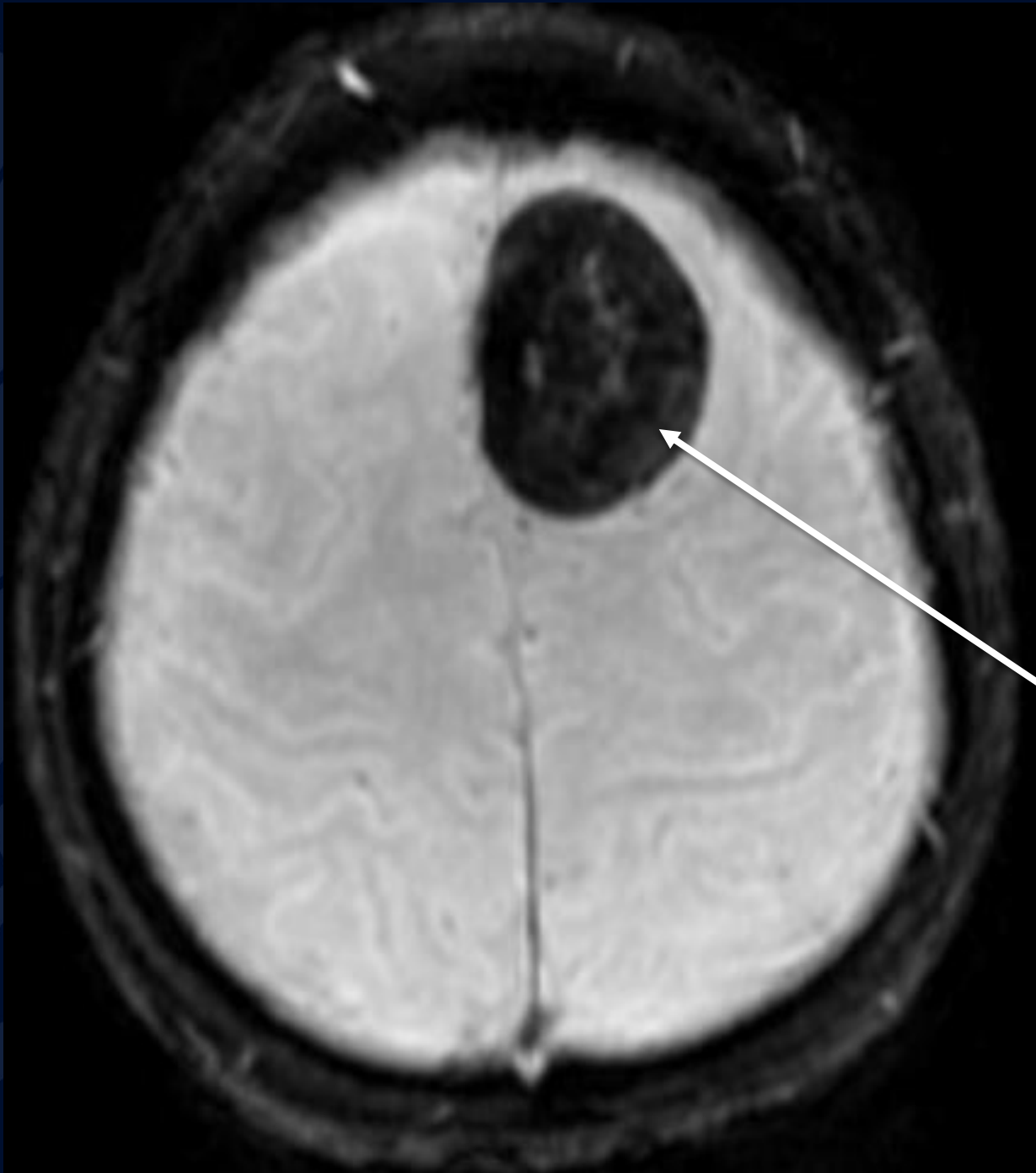

Axial Gradient
Echo

Blooming
artifact



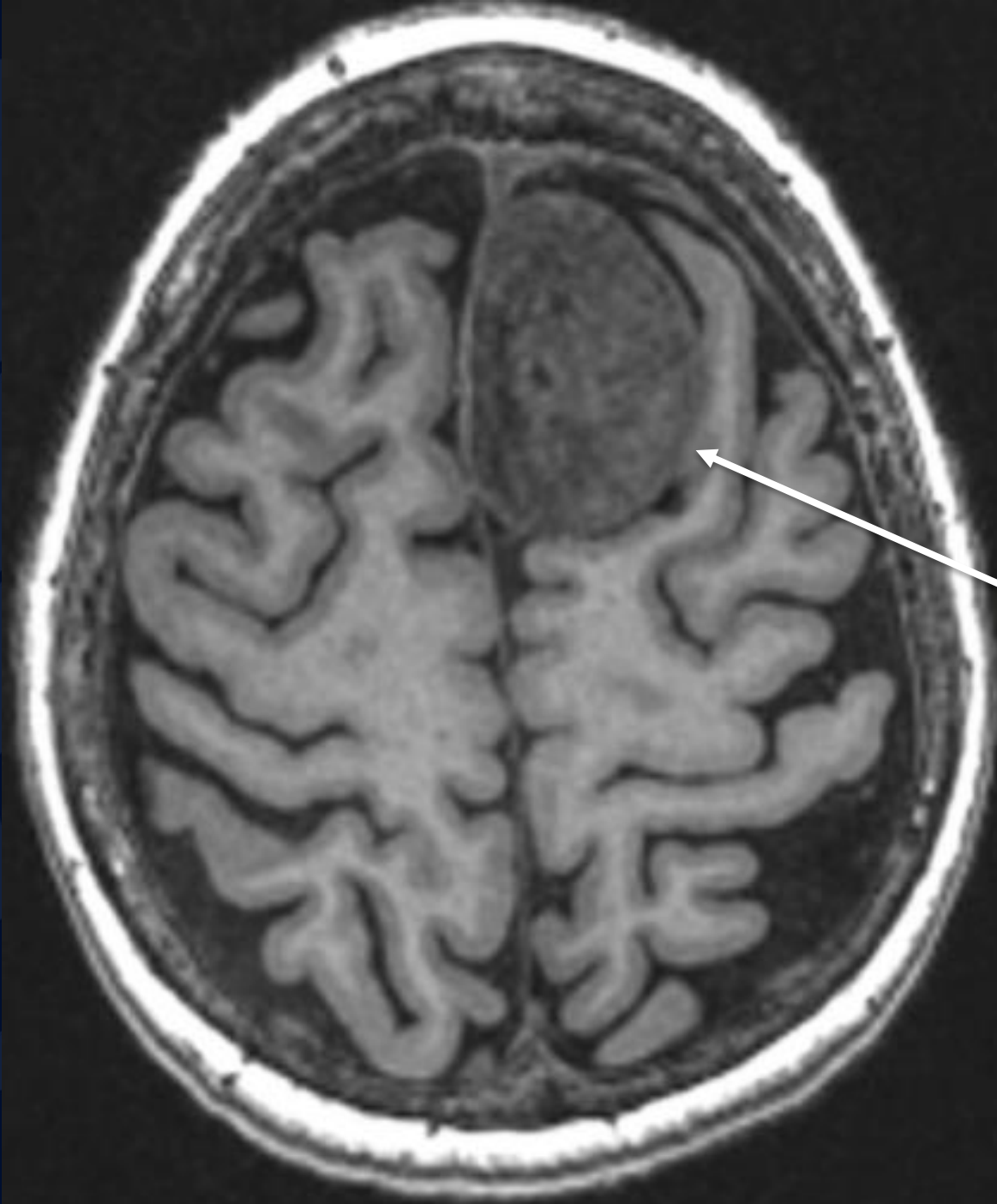

Axial T1 Pre-contrast

Isointense extra axial mass



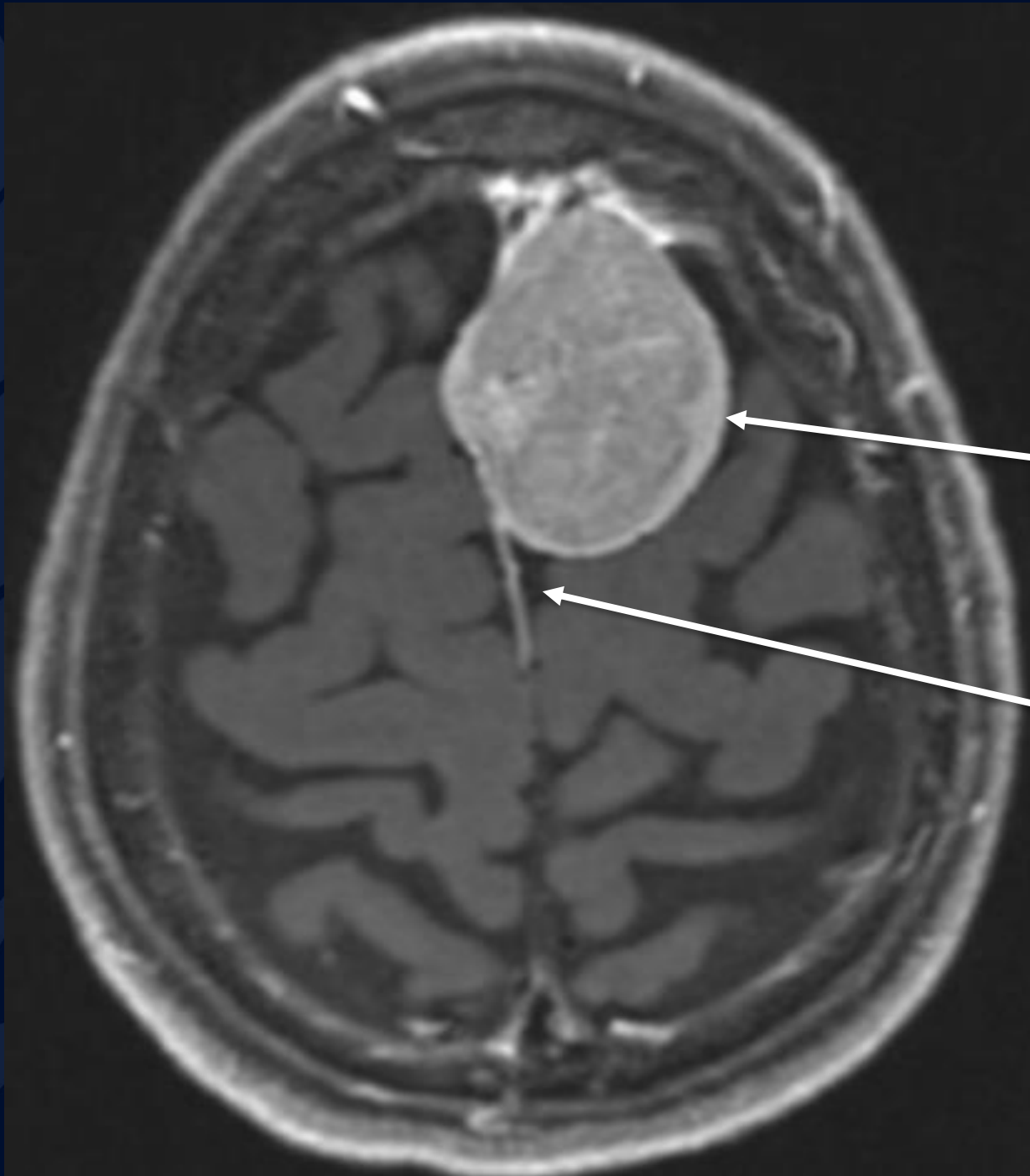

Axial T1 Post-contrast

Homogeneously enhancing extra axial mass

Dural tail sign

Meningioma

- When small, are often found incidentally in asymptomatic patients.
- Often, they cause concern as they are mistakenly deemed to be the cause of vague symptoms, most frequently headaches. Larger tumors or those with adjacent edema or abutting particularly sensitive structures can present with a variety of symptoms.
- Most common presentations: headache: 36%, paresis: 22%, change in mental status: 21%
- Meningiomas may also become clinically apparent due to mass effect depending on their location:
 - Supratentorial: 85-90%
 - Parasagittal, convexities (45%): seizures and hemiparesis
 - Sphenoid ridge (15-20%)
 - Olfactory groove/ planum sphenoidale (10%): anosmia, Foster Kennedy syndrome
 - Juxtapellar (5-10%): visual field defects, cranial nerve deficits
 - Infratentorial (5-10%): obstructive hydrocephalus, cranial nerve deficits
 - Miscellaneous intradural (<5%): intraventricular meningioma, optic nerve meningioma, Occasionally transosseous or intraosseous involvement with prominent hyperostosis may result in local mass effect.

Imaging Features

- Typical imaging features include a dural-based, extra-axial mass with a cerebrospinal fluid “cleft” at the brain-tumor interface. Most show intense enhancement with slow washout of contrast.
- On CT, most are iso- to hyperdense and may show calcification, hyperostosis of adjacent bone, and dilation of adjacent paranasal sinuses (pneumosinus dilatans).
- MRI signal can vary depending on tumor cellularity, presence of necrosis or calcification, or microcystic change. True brain invasion can be challenging to accurately predict by imaging. Features such as pial hypervascularity can predict a challenge of obtaining an easy surgical plane at the brain-tumor interface.

Imaging Signs

- CSF Cleft sign
- Dural tail
- White matter "Buckling" sign
- Sunburst or spoke wheel appearance of vessels
- Mother-in-law sign on angiogram: early arterial enhancement; delayed enhancement persist (comes early and stays late)

Treatment & Prognosis

- Treatment is usually with surgical excision. If only incomplete resection is possible (especially at the base of the skull), then external-beam radiation therapy (or even brachytherapy) can be used. Radiation has been shown to improve local control and prolongs overall survival.
- No widespread chemotherapeutic/systemic therapy has been proven to be efficacious although some mTOR inhibitor and antiangiogenic treatments show promise.
- The Simpson grade correlates the degree of surgical resection completeness with symptomatic recurrence rate, which also varies with grade and length of follow-up. Metastatic disease is rare but has been reported.

References

- Robert I. Grossman, David M. Yousem. *Neuroradiology*. (2003) ISBN: 9780323005081 - Google Books
- Wallace E. The Dural Tail Sign. *Radiology*. 2004;233(1):56-57. doi:10.1148/radiol.2331021332
- Elster A, Challa V, Gilbert T, Richardson D, Contento J. Meningiomas: MR and Histopathologic Features. *Radiology*. 1989;170(3 Pt 1):857-62. doi:10.1148/radiology.170.3.2916043
- Filippi CG, Edgar MA, Uluğ AM et-al. Appearance of meningiomas on diffusion-weighted images: correlating diffusion constants with histopathologic findings. *AJNR Am J Neuroradiol*. 2001;22 (1): 65-72. *AJNR Am J Neuroradiol* (full text) - Pubmed citation
- Agrawal V, Ludwig N, Agrawal A, Bulsara K. Intraosseous Intracranial Meningioma. *AJNR Am J Neuroradiol*. 2007;28(2):314-5. PMC7977404
- Lee W, Chang K, Choe G et al. MR Imaging Features of Clear-Cell Meningioma with Diffuse Leptomeningeal Seeding. *AJNR Am J Neuroradiol*. 2000;21(1):130-2. PMC7976343
- Louis D, Ohgaki H, Wiestler O et al. The 2007 WHO Classification of Tumours of the Central Nervous System. *Acta Neuropathol*. 2007;114(2):97-109. doi:10.1007/s00401-007-0243-4
- Harry S. Greenberg, William F. Chandler, Howard M. Sandler. *Brain Tumors*. (1999) ISBN: 9780195129588 - Google Books
- Siegelman E, Mishkin M, Taveras J. Past, Present, and Future of Radiology of Meningioma. *Radiographics*. 1991;11(5):899-910. doi:10.1148/radiographics.11.5.1947324
- Ginsberg L. Radiology of Meningiomas. *J Neurooncol*. 1996;29(3):229-38. doi:10.1007/BF00165653